T6 vertebra:  
superior view



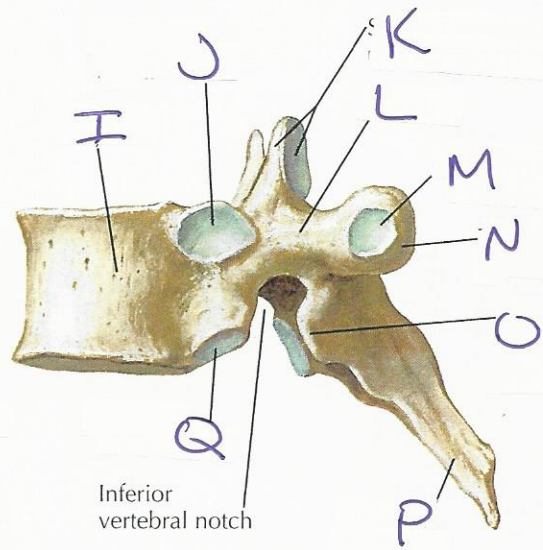

T6 vertebra:  
lateral view



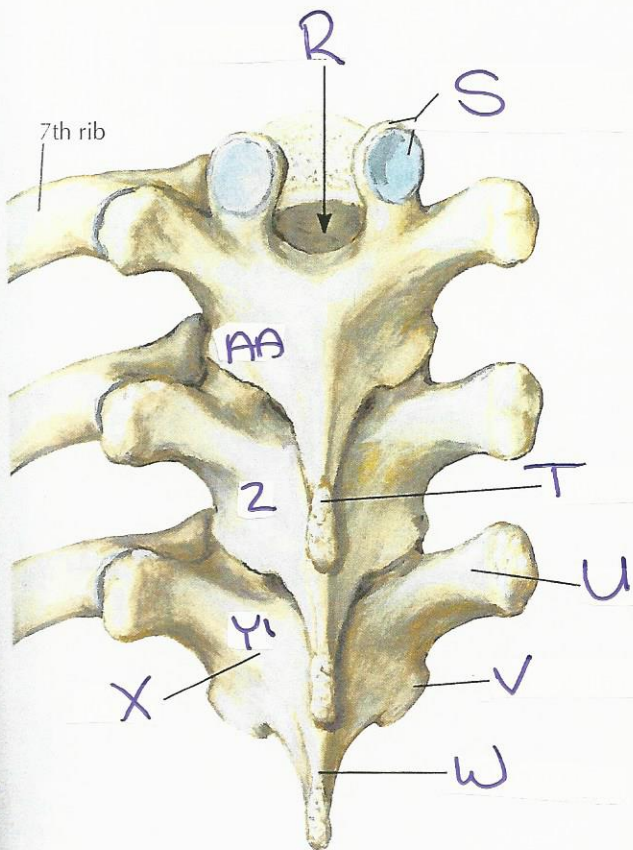

T7, T8, and T9 vertebrae:  
posterior view



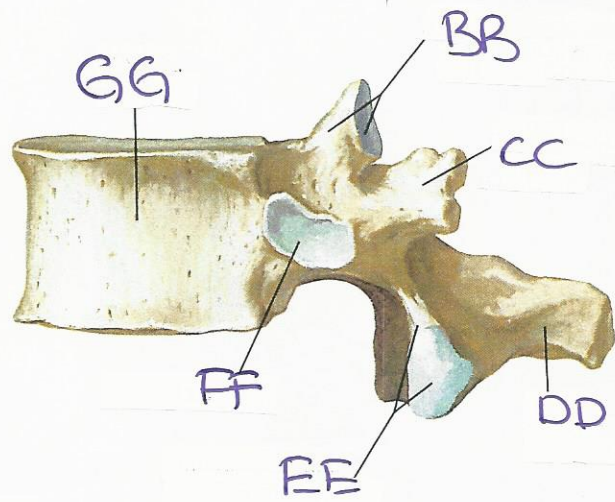

T12 vertebra:  
lateral view

*F. Netter M.D.*