Clavicle and Sternoclavicular Joint

See also Plates 183, 186

Right clavicle



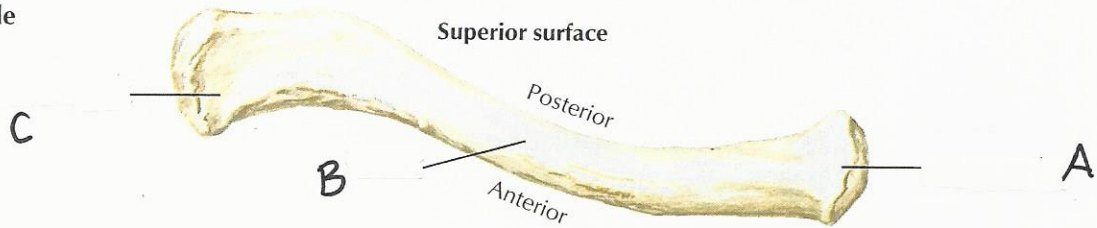

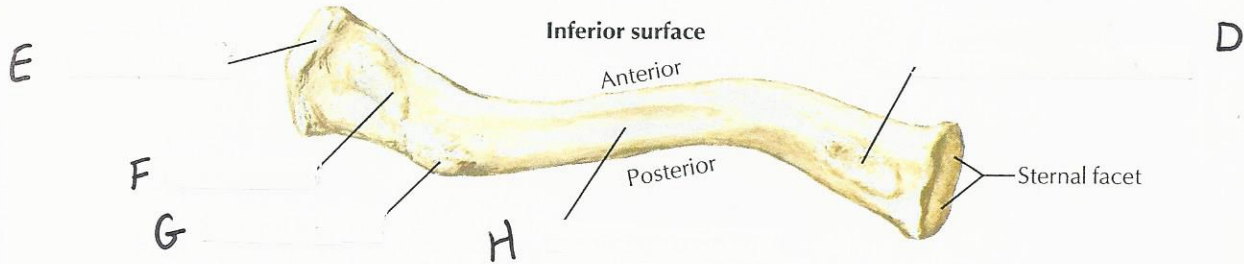

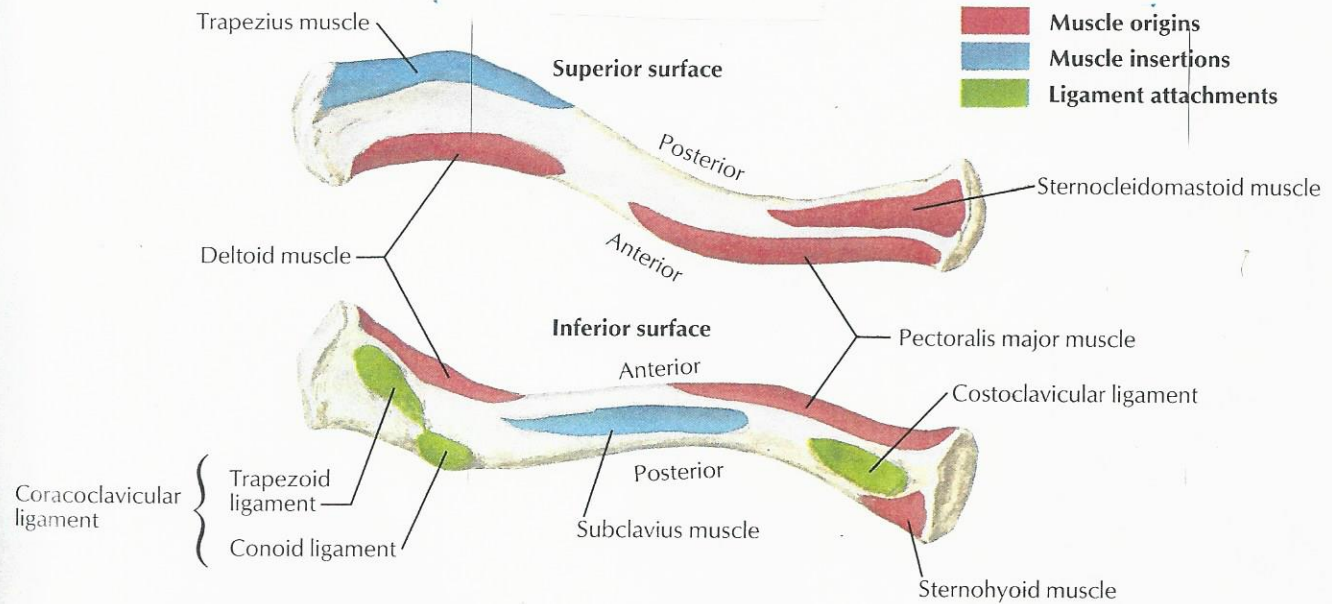

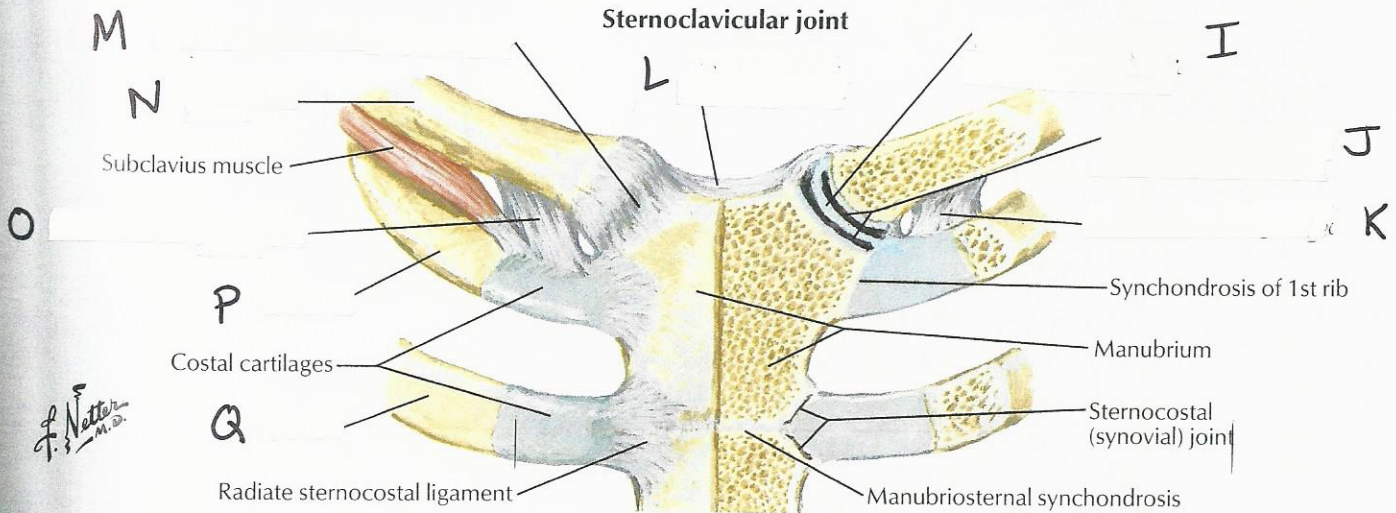

F. Netter M.D.