# Cervical Vertebrae: Atlas and Axis

See also Plates 21, 22



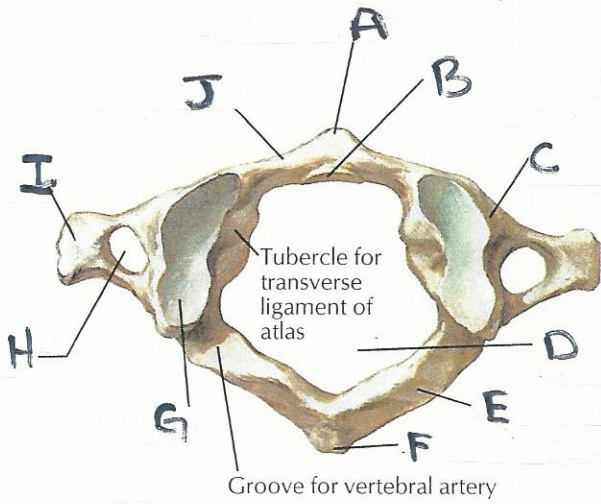

Atlas (C1): superior view



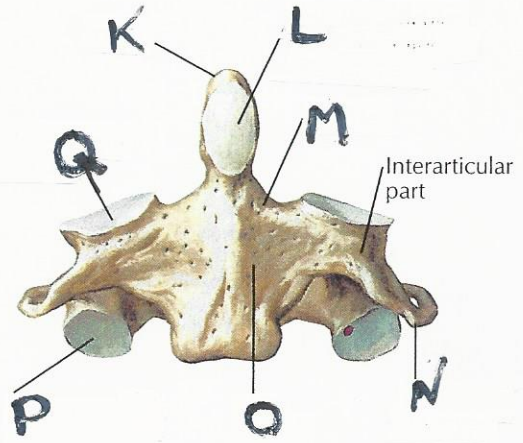

Axis (C2): anterior view



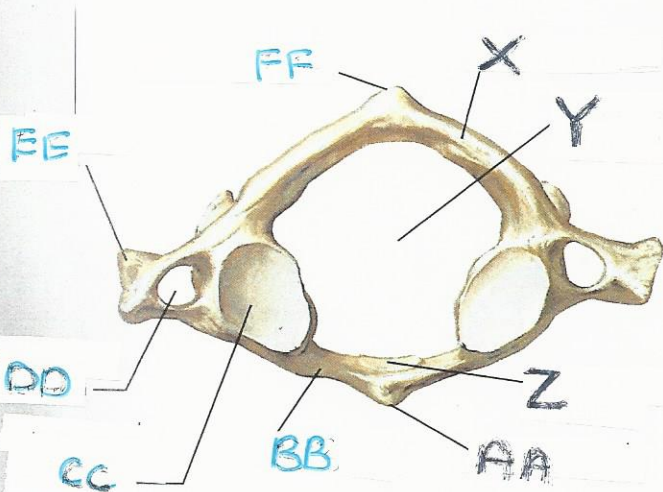

Atlas (C1): inferior view



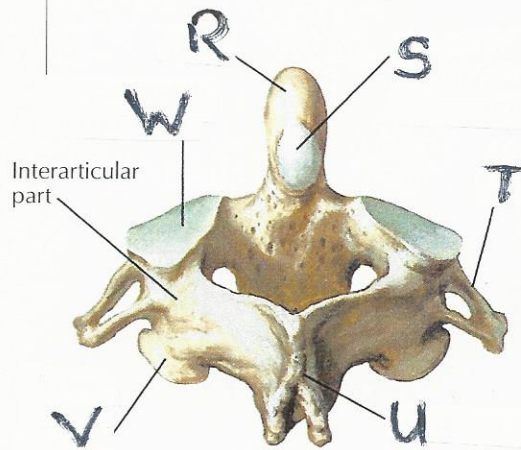

Axis (C2): posterosuperior view



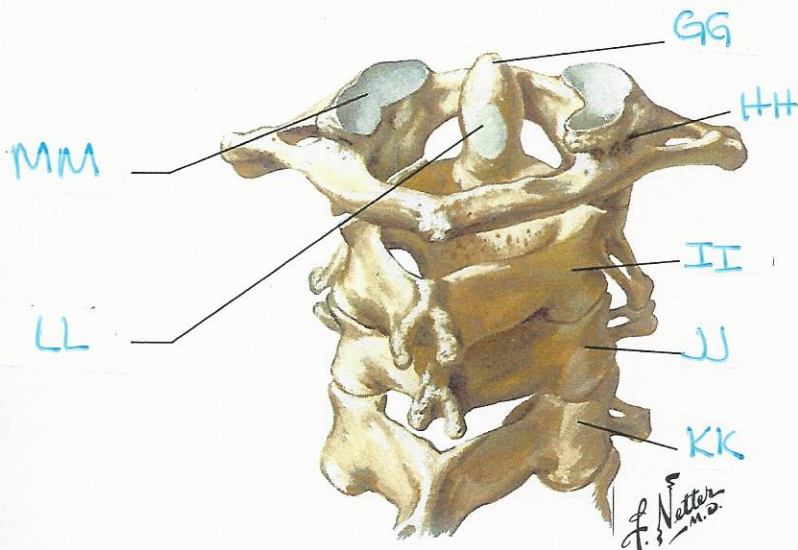

*F. Netter M.D.*