Bones of Elbow

See also Plate 437

Right elbow



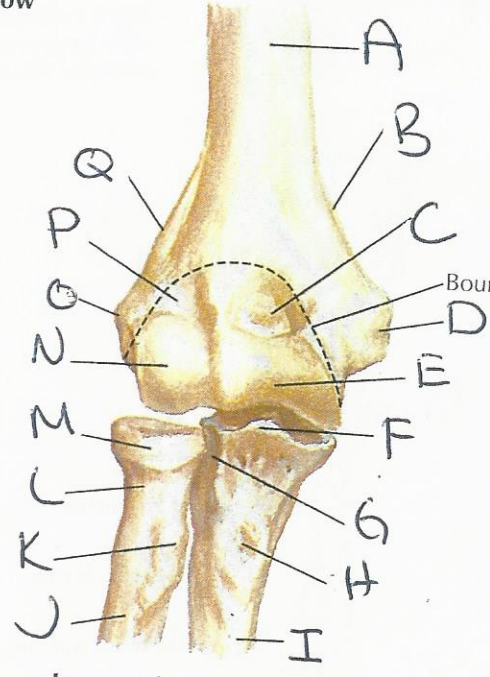

In extension: anterior view



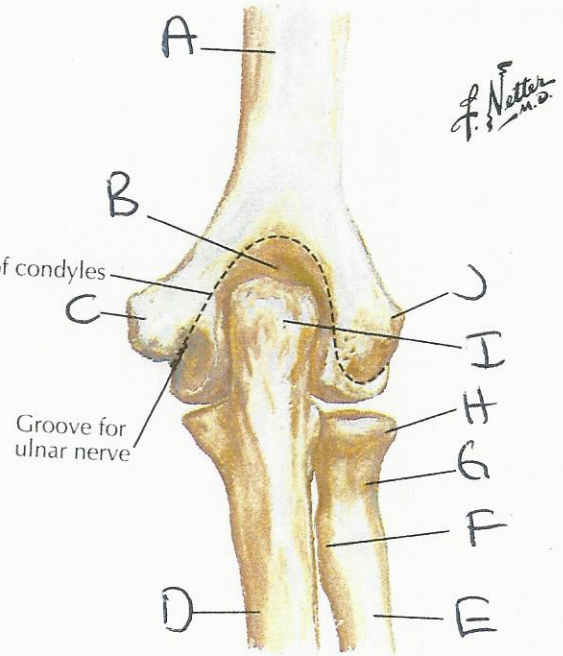

In extension: posterior view



In extension: lateral view



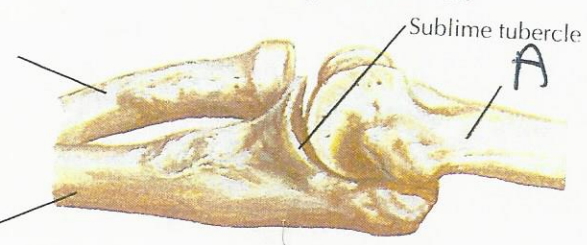

In extension: medial view



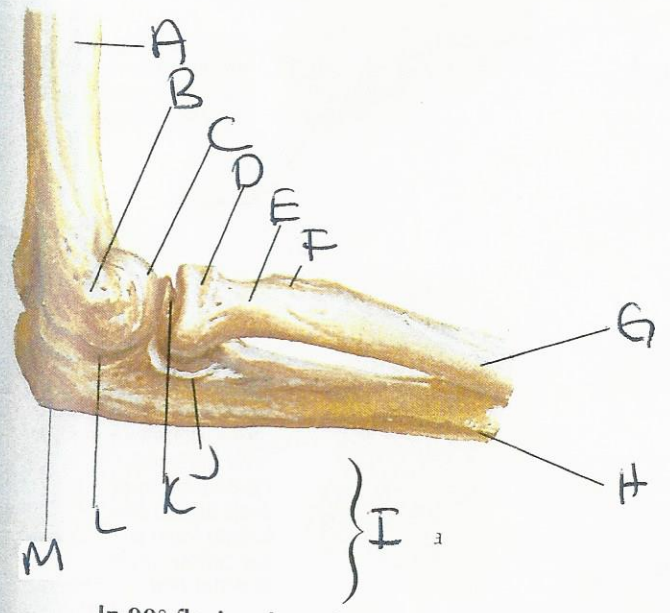

In 90° flexion: lateral view



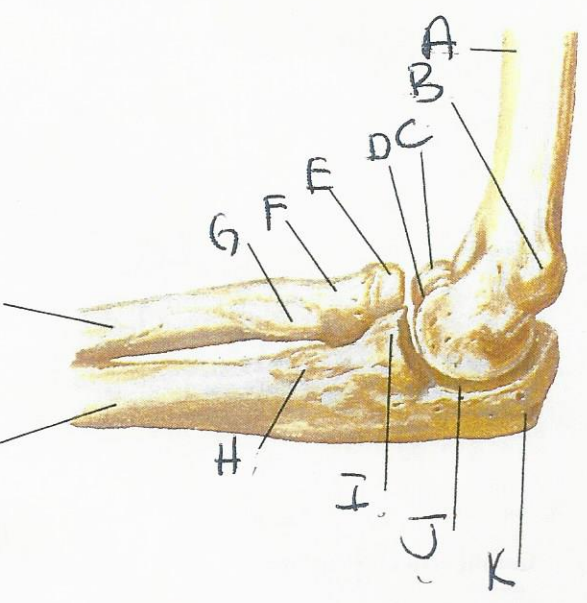

In 90° flexion: medial view